











What is the best diagnosis?

- A. Nodular basal cell carcinoma
- B. Sebaceoma
- C. Cylindroma
- D. Trichoblastoma
- E. Spiradenoma

Spiradenoma

Pearls



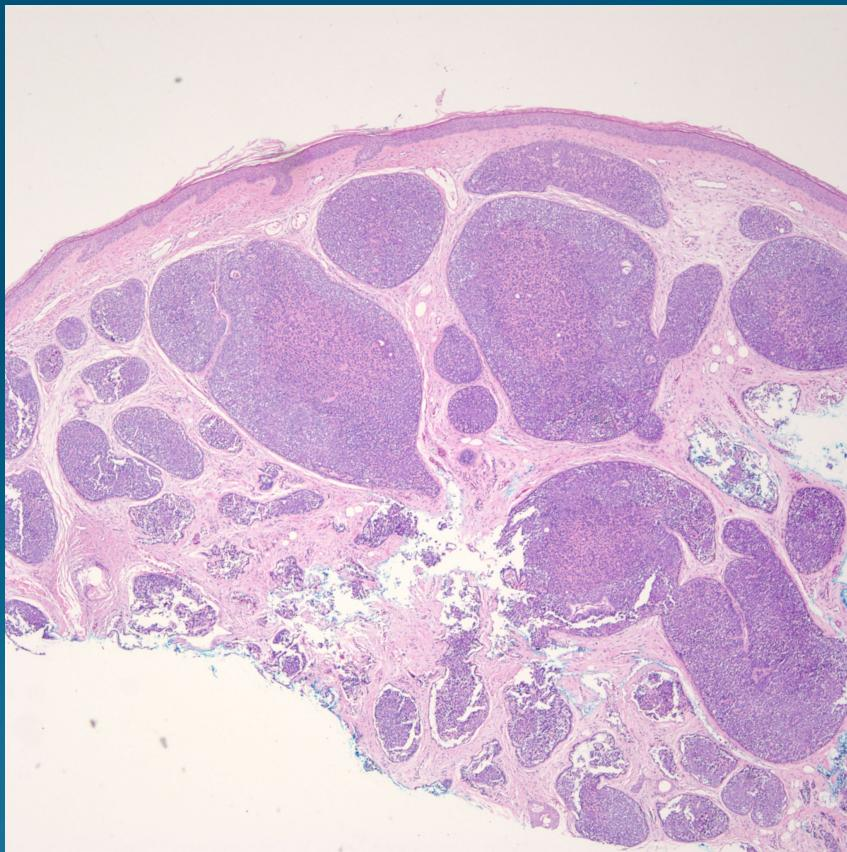

- Multiple circumscribed dermal nodules of basaloid cells alternating with clear cells
- Multiple foci of hyalinized droplets of basement membrane
- Focal ductal differentiation